

CASE REPORT

Open Access



Recurrence of visceral and muco-cutaneous leishmaniasis in a patient under immunosuppressive therapy

Gilles Darcis^{1*}, Gert Van der Auwera², Jean-Baptiste Giot¹, Marie-Pierre Hayette¹, Françoise Tassin¹, Jorge Arrese Estrada¹, Lieselotte Cnops², Michel Moutschen¹, Laurence de Leval³ and Philippe Leonard¹

Abstract

Background: Leishmaniasis is a protozoan disease caused by parasites of the genus *Leishmania*, transmitted to humans by sandflies. The diagnosis of leishmaniasis is often challenging as it mimics many other infectious or malignant diseases. The disease can present in three ways: cutaneous, mucocutaneous, or visceral leishmaniasis, which rarely occur together or consecutively.

Case presentation: The patient was a 52 years old immunosuppressed Belgian woman with a long history of severe rheumatoid arthritis. She underwent bone marrow biopsy to explore thrombocytopenia. Diagnosis of visceral leishmaniasis was made by identification of Leishman Donovan (LD) bodies in macrophages. Treatment with liposomal amphotericin B was successful. She later developed cutaneous leishmaniasis treated with amphotericin B lipid complex. She next presented with relapsing cutaneous lesions followed by rapidly progressing lymphadenopathies. Biopsy confirmed the diagnosis of leishmaniasis. Treatments by miltefosine, amphotericin B, N-methyl-glucamine antimoniate were subsequently initiated. She later presented a recurrent bone marrow involvement treated with intramuscular paromomycin and miltefosine. She died two years later from leukemia. At the time of death, she presented with a mucosal destruction of the nose. A *Leishmania*-specific PCR (Polymerase Chain Reaction) identified *L. infantum* as etiological agent.

Conclusions: Clinicians should be aware of the potential concomitant or sequential involvement of multiple anatomic localizations of *Leishmania* in immunosuppressed patients.

Keywords: Cutaneous leishmaniasis, Mucosal leishmaniasis, Visceral leishmaniasis, Immunosuppression, Parasitology, Microbiology

Background

Leishmaniasis is a protozoan disease caused by more than 20 species of the genus *Leishmania* and transmitted to humans by the bite of sandflies. The diagnosis of leishmaniasis is often challenging as it mimics many other infectious or malignant diseases.

Three patterns of infection are described: cutaneous (CL), mucosal (ML) and visceral leishmaniasis (VL). CL usually presents as papules, plaques, ulcers or nodules and occurs mostly on exposed areas of the skin. ML is characterized by destructive lesions mainly affecting the

nose and the mouth. VL, also known as kala-azar or black fever, is a potentially fatal disease. Symptoms include fever, weight loss, hepato- and splenomegaly. Anemia and thrombocytopenia occur when parasites accumulate in the bone marrow. VL widely predominates in poor rural and suburban areas of India, Bangladesh, Sudan, Ethiopia and Brazil while CL is more broadly distributed and occurs in the south and central American countries, the Mediterranean basin, and from the Middle East to Central Asia [1]. ML is mostly observed in Latin America.

L. infantum is well recognized as the etiological agent of VL in southern Europe and is much less commonly reported as a cause of CL [2]. Mucosal

* Correspondence: gdarcis@chu.ulg.ac.be

¹Centre Hospitalier Universitaire (CHU) de Liège, Liège, Belgium
Full list of author information is available at the end of the article



forms of *L. infantum* infection are very rare [3–5]. Concomitant or consecutive cutaneous or mucosal with visceral clinical manifestations of leishmaniasis have been seldom described. Herein we report the first case of an immunosuppressed woman who presented the entire spectrum of the disease and we discuss its clinical significance.

Case presentation

The patient was a Belgian woman born in 1956 with a long history of severe rheumatoid arthritis (RA) complicated by vasculitis and cryoglobulinemia, and treated with etanercept, ciclosporin and methylprednisolone. She had only travelled to Spain in 2004.

In 2006 she developed mild anemia, thrombocytopenia and splenomegaly which were interpreted as manifestations of Felty syndrome. Screening for infectious diseases including HIV was negative. In March 2007 she was diagnosed with stage IIB EBV-negative classical Hodgkin lymphoma, based on an inguinal lymph node biopsy. The patient was treated with four cycles of C-MOPP (cyclophosphamide, vincristine, procarbazine and prednisone) plus radiation therapy targeting the left inguinal region. While undergoing chemotherapy she had persistent neutropenia (neutrophils: $1390/\text{mm}^3$, norm: $2100\text{--}8000/\text{mm}^3$) thrombocytopenia (thrombocytes: $43,000/\text{mm}^3$, norm: $170,000\text{--}400,000/\text{mm}^3$) and increasing splenomegaly. The markedly enlarged spleen (850 g) was surgically removed and showed marked histiocytic infiltrate of the red pulp, hemophagocytosis, and reactive polytypic plasma cells. Since thrombocytopenia was still increasing, she underwent bone marrow biopsy and aspirate in 2008. Diagnosis of VL was made by identification of

Leishman Donovan (LD) bodies in macrophages after Giemsa staining (Fig. 1a). Serum antibody tests (indirect immunofluorescence) were positive for *L. braziliensis*, *L. infantum* and *L. tropica* due to cross reactions between species. In retrospect, *Leishmania* was also detected in the splenic sections (Fig. 1b).

Treatment with liposomal amphotericin B (4 mg/kg for 10 days) was successful. Due to immunosuppression, secondary prophylaxis with monthly amphotericin B was given as proposed for patients with HIV coinfection [6], but stopped after only 2 doses because of medical costs issues.

In 2009, etanercept treatment was replaced by rituximab twice a year. She developed multiple cutaneous nodular lesions mainly located in the left elbow and the buttocks. Histopathology was performed. LD bodies were evident within macrophages (Fig. 1c). Amphotericin B lipid complex treatment (5 mg/kg for 10 days) allowed for complete healing of the lesions. Secondary prophylaxis with monthly amphotericin B was again given. In 2010, despite secondary prophylaxis, she presented with relapsing cutaneous lesions followed by rapidly progressing lymphadenopathies (cervical, subclavicular, sub- and sus-diaphragmatic) on PET/CT. Lymph node biopsy showed massive macrophagic infiltrate comprising LD bodies. Rituximab was stopped. Treatment by miltefosine (50 mg bd) was instituted but then stopped because of digestive intolerance. Amphotericin B was reintroduced but failed, probably because of resistance. N-methyl-glucamine antimoniate (20 mg/kg), more recently used with success by other groups when multiple failures or relapses occur after treatment with liposomal amphotericin B [7], was subsequently initiated

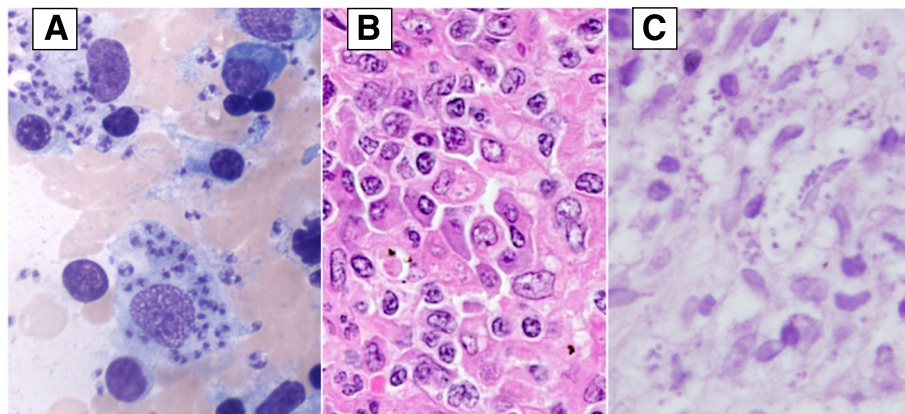

Fig. 1 Visceral and cutaneous leishmaniasis. **a.** Bone marrow aspirate: May Grunwald Giemsa (original magnification: $\times 1000$) showing two macrophages with abundant cytoplasm containing innumerable *Leishmania* amastigotes. **b.** Spleen histology: High power view of the splenic red pulp comprising a prominent infiltrate of histiocytes and plasma cells; the histiocytes show numerous cytoplasmic punctate bodies surrounded by a clear halo, suggestive of Leishman bodies (hematoxylin eosin staining; original magnification: $\times 400$). **c.** Cutaneous histology: Diffuse infiltrate in the upper dermis consisting of predominantly large histiocytes, plasma cells and a few lymphocytes. Protozoan *leishmania*, visualized as multiple gray-blue bodies within the vacuolated cytoplasm of histiocytes (hematoxylin eosin staining)

and then stopped after the patient experienced torsade de pointes. Cutaneous lesions disappeared and PET/CT showed an almost full metabolic response with disappearance of adenopathy. However, she later presented thrombocytopenia due to recurrent bone marrow involvement which was successfully treated with intramuscular paromomycin (15 mg/kg) and miltefosine (50 mg bd) for 28 days.

In 2012, she presented few relapsing cutaneous lesions requiring topical treatment. Two years later she was diagnosed with chronic myelomonocytic leukemia and died in 2015 from blastic crisis. At the time of death, she presented with a mucosal destruction of the nose clearly visible on a CT scan performed a few days before she died (Fig. 2). Autopsy was performed to confirm the mucosal involvement by *Leishmania*. A real-time *Leishmania*-specific PCR [8] performed on the nasal biopsy was positive (cycle threshold value 23,87) and molecular HSP70-typing identified *L. infantum* as etiological agent [9].

Discussion and conclusion

L. infantum is the etiological agent of VL in Europe where it is endemic in the Mediterranean region. Dogs are considered the major reservoir and sandflies are the only proven vectors of this zoonotic protozoan disease [10]. The incidence of VL associated with the transmission of *L. infantum* has been declining in many foci where living standards have improved. Immunosuppression

confers a higher risk of clinical disease due to *L. infantum*. While visceral and cutaneous manifestations of *L. infantum* are quite common, mucosal presentation is rare and has been only sporadically described. Association of cutaneous and visceral involvement has been reported in patients co-infected with HIV [11]. Simultaneous mucosal and visceral manifestations have been described in corticosteroid-treated patients [12]. Interestingly, Souza et al. very recently reported patients from an endemic area of leishmaniasis, treated for RA, who presented with recurrent CL or ML [13]. However, we believe that this case report is the first example of *L. infantum* infection with recurrent visceral, cutaneous and finally mucosal involvement. The development of all these clinical manifestations has been facilitated by immunosuppressive therapy required to control a severe RA.

This case also demonstrates that the diagnosis of leishmaniasis is often challenging as it mimics many other infectious or malignant diseases. The scarcity of leishmaniasis in non-endemic settings like Belgium makes the diagnosis even more difficult and contributed to the delay before diagnosis. Thrombocytopenia was first thought related to hypersplenism. Following splenectomy, persistent thrombocytopenia could be caused by numerous conditions and manifestations of VL are often misinterpreted as symptoms of malignancies, other infectious or autoimmune diseases such as systemic lupus erythematosus [14]. Discussion of cutaneous lesions is also challenging since CL mimics other infectious conditions including mycobacteriosis or inflammatory diseases such as nummular dermatitis or psoriasis. Moreover, cutaneous lesions could have been considered as post-kala-azar dermal leishmaniasis. However, the recurrence of cutaneous lesions together with VL relapse as well as the localized nature of the cutaneous lesions rather suggests CL. Diagnosis of mucosal lesions located in the nose is complex since lesions often mimic neoplastic processes or necrotizing vasculitis [15].

In conclusion, this exceptional case highlights that clinicians should be aware of the potential concomitant or sequential involvement of multiple anatomic localizations of leishmaniasis in immunosuppressed patients. This observation is particularly relevant given the risk of emergence of leishmaniasis in Europe consequent to the increasing worldwide travelling of humans and domestic dogs, increasing flow of migrants from the Middle East to Europe and climatic changes [16]. Indeed, the occurrence of sandflies in Central Europe and in adjacent regions of Western-Europe is established and sandflies have been found in several parts of Germany and Belgium [17]. Thus local acquisition of leishmaniasis in Belgium is not totally excluded.



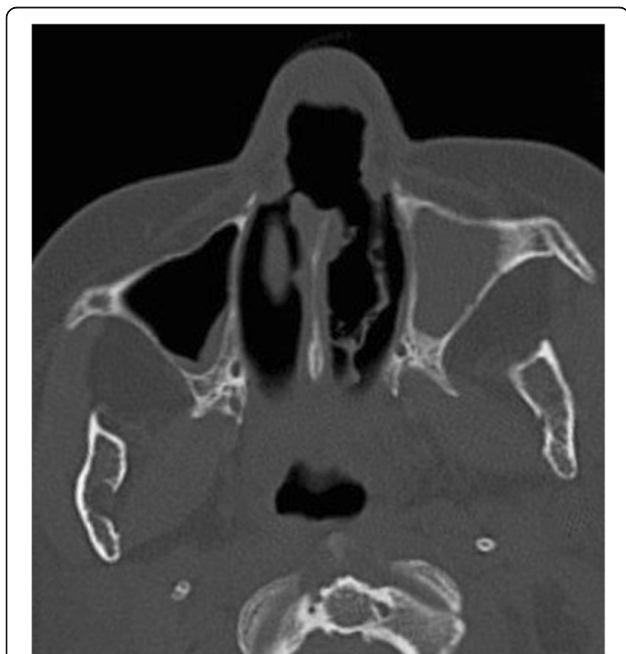

Fig. 2 Mucosal leishmaniasis. CT scan showing left maxillary sinusitis and centimetric perforation of the nasal septal cartilage

Abbreviations

CL: Cutaneous leishmaniasis; C-MOPP: Cyclophosphamide, vincristine, procarbazine and prednisone; LD bodies: Leishman Donovan bodies; ML: Mucosal Leishmaniasis; PCR: Polymerase Chain Reaction; VL: Visceral leishmaniasis

Acknowledgements

Not applicable.

Funding

The authors declare no competing financial interests. This work was supported by the Belgian Fund for Scientific Research (FRS-FNRS, Belgium).

Availability of data and materials

The datasets used and/or analyzed during the current study are available from the corresponding author on reasonable request.

Authors' contributions

GD, JBG, MM and PL managed the patient. GVDA, MPH and LC performed and analyzed antibody testing and PCR. FT, LDL and JAE performed anatomopathological examination. All authors have been involved in drafting the manuscript as well as revising it critically for important intellectual content. All authors participated to literature search. All authors read and approved the final manuscript.

Ethics approval and consent to participate

Not Applicable.

Consent for publication

Consent to publish was obtained from a next-of-kin after the patient's death.

Competing interests

The authors declare that they have no competing interests.

Publisher's Note

Springer Nature remains neutral with regard to jurisdictional claims in published maps and institutional affiliations.

Author details

¹Centre Hospitalier Universitaire (CHU) de Liège, Liège, Belgium. ²Institute of Tropical Medicine, Antwerp, Belgium. ³Service of clinical Pathology, Lausanne University Hospital, Lausanne, Switzerland.

Received: 6 March 2017 Accepted: 27 June 2017

Published online: 07 July 2017

References

- Alvar J, Velez ID, Bern C, Herrero M, Desjeux P, Cano J, et al. Leishmaniasis worldwide and global estimates of its incidence. *PLoS One*. 2012;7:e35671.
- del Giudice P, Marty P, Lacour JP, Perrin C, Pratlong F, Haas H, et al. Cutaneous leishmaniasis due to *Leishmania infantum*. Case reports and literature review. *Arch Dermatol*. 1998;134:193–8.
- Ramos A, Munez E, Garcia-Dominguez J, Martinez-Ruiz R, Chicharro C, Banos I, et al. Mucosal leishmaniasis mimicking squamous cell carcinoma in a liver transplant recipient. *Transpl Infect Dis*. 2015;17:488–92.
- Jeziorski E, Dereure J, Mac Bullen G, Blanchet C, Ludwig C, Costes V, et al. Mucosal relapse of visceral leishmaniasis in a child treated with anti-TNFalpha. *Int J Infect Dis*. 2015;33:135–6.
- Pampin Franco A, Gamo Villegas R, Caro-Gutierrez D, Lopez-Estebarez JL, Pinedo F. Mucosal leishmaniasis of the tongue caused by *Leishmania infantum* in an immunocompetent woman. *Int J Dermatol*. 2015;54:e39–41.
- Lopez-Velez R, Videla S, Marquez M, Boix V, Jimenez-Mejias ME, Gorgolas M, et al. Amphotericin B lipid complex versus no treatment in the secondary prophylaxis of visceral leishmaniasis in HIV-infected patients. *J Antimicrob Chemother*. 2004;53:540–3.
- Morizot G, Jouffroy R, Faye A, Chabert P, Belhouari K, Calin R, et al. Antimony to cure visceral Leishmaniasis unresponsive to liposomal Amphotericin B. *PLoS Negl Trop Dis*. 2016;10:e0004304.
- Van Os L, Cnops L, Van Esbroeck M, Dhuhghaill SN, De Keizer RJ, Asselman V, et al. Slowly progressive Keratouveitis in a patient with known systemic Leishmaniasis and HIV. *Ocul Immunol Inflamm*. 2015;23:248–51.
- Van der Auwera G, Maes I, De Doncker S, Ravel C, Cnops L, Van Esbroeck M, et al. Heat-shock protein 70 gene sequencing for *Leishmania* species typing in European tropical infectious disease clinics. *Euro Surveill*. 2013;18:20543.
- Maia C, Cardoso L. Spread of *Leishmania infantum* in Europe with dog travelling. *Vet Parasitol*. 2015;213:2–11.
- Postigo C, Llamas R, Zarco C, Rubio R, Pulido F, Costa JR, et al. Cutaneous lesions in patients with visceral leishmaniasis and HIV infection. *J Inf Secur*. 1997;35:265–8.
- Pittalis S, Nicastrì E, Spinazzola F, Ghirga P, De Marco M, Paglia MG, et al. *Leishmania infantum* leishmaniasis in corticosteroid-treated patients. *BMC Infect Dis*. 2006;6:177.
- Souza RM, Andrade HFJ, Duarte MI, Braz LM, Schubach AO, Silva FC, et al. Reactivation of cutaneous and mucocutaneous tegumentary leishmaniasis in rheumatoid arthritis patients: an emerging problem? *Rev Inst Med Trop Sao Paulo*. 2017;59:e6.
- Santana IU, Dias B, Nunes EA, Rocha FA, Silva FS Jr, Santiago MB. Visceral leishmaniasis mimicking systemic lupus erythematosus: case series and a systematic literature review. *Semin Arthritis Rheum*. 2015;44:658–65.
- Cobo F, Rodriguez-Granger J, Gomez-Camarasa C, Sampedro A, Aliaga-Martinez L, Navarro JM, et al. Localized mucosal leishmaniasis caused by *Leishmania infantum* mimicking cancer in the rhinolaryngeal region. *Int J Infect Dis*. 2016;50:54–6.
- Ready PD. Leishmaniasis emergence in Europe. *Euro Surveill*. 2010;15:19505.
- Aspöck H, Gerersdorfer T, Formayer H, Walochnik J. Sandflies and sandfly-borne infections of humans in Central Europe in the light of climate change. *Wien Klin Wochenschr*. 2008;120:24–9.

Submit your next manuscript to BioMed Central and we will help you at every step:

- We accept pre-submission inquiries
- Our selector tool helps you to find the most relevant journal
- We provide round the clock customer support
- Convenient online submission
- Thorough peer review
- Inclusion in PubMed and all major indexing services
- Maximum visibility for your research

Submit your manuscript at
www.biomedcentral.com/submit

